Check for updates

CORRESPONDENCE OPEN Potential value of pre-planned imaging of bone disease in multiple myeloma

© The Author(s) 2023

Blood Cancer Journal (2023)13:105; https://doi.org/ 10.1038/s41408-023-00880-0

Dear Editor,

International consensus for monitoring bone disease in multiple myeloma (MM) by imaging is to perform these at disease progression or clinical suspicion [1].

Still MM is a heterogeneous disease where progression of lytic bone disease can be observed in patients in biochemical remission without symptoms. In one study progression of lytic bone disease was seen before biochemical progression in 15% of patients [2].

Studies exploring pre-planned sequential imaging are limited and have not revealed substantial clinical value, possibly because of the low sensitivity of conventional radiography [3–5]. WBLDCT (Whole Body Low Dose CT) has demonstrated superiority compared to conventional radiography in detecting bone lesions [4], and therefore WBLDCT has replaced conventional radiography as the gold standard [1].

Progressive osteolytic disease traditionally defines clinical progression and need for treatment of MM [6]. More findings of progressive bone disease with standard use of WBLDCT instead of conventional X-ray could allow earlier treatment and challenge the current recommendations. This investigation of preplanned imaging is a sub-study of the Magnolia study in MM (EudraCT number 2014-002494-12).

Magnolia investigates the effect of giving zoledronic acid (ZOL) for 2 vs 4 years. We prospectively monitored newly diagnosed patients with symptomatic MM for up to 4 years after diagnosis. An amendment allowed patients treated with ZOL for 2 years to be included at 2-year-randomization. Study centers in Denmark and Norway did monthly outpatient visits, disease evaluations and blood biobanking. Further, quality of life (QoL) questionnaires, EORTC QLQ CTC30, were conducted every 6 months the first 2 years and every 3 months from year 2-4 and WBLDCT was performed according to guidelines [1]. In addition, pre-planned WBLDCT was conducted at 0, 12, 24, 30, 36, 42, 48 months after diagnosis. The reason for increased frequency of QoL measurements and WBLCT after randomization at 24 months was to strengthen comparison of continued ZOL and stopped treatment. All imaging was evaluated compared to latest imaging and imaging taken at inclusion by a local radiologist. Progressive bone disease (PBD) was defined: ">25% increase in size of existing osteolytic lesions or new osteolytic lesions (both at least 10 mm increase/diameter), fractures, spontaneous fractures or lesions needing irradiation therapy or surgery". Detailed description of methods are shown in Supplementary material. The trial was performed in accordance with the Declaration of Helsinki and approved by Regional Committees on Health Research Ethics for Southern Denmark (EPN S-20140138) and Norway (EPN REK 2015/626).

RESULTS

In total, 840 WBLDCTs were performed in 267 patients. Median follow-up was 22.3 months. Patient characteristics are presented in Table 1. A total of 37 cases of PBD were detected. (Fig. 1a).

Eleven cases of PBD were found in the study period by WBLDCT done by clinical indication, hereof 1 case of vertebral collapse. Pre-planned imaging added 26 PBD cases. Of these 26 cases, however, four had biochemical progression and 1 had significant anemia. Using current imaging recommendations these 5 cases should have been found by clinician initiated imaging [1]. Reclassifying these 5 patients, still 21 cases of PBD were identified by pre-planned imaging, hereof 3 cases of spontaneous fracture (Fig. 1).

QoL questionnaire data (filled before visit where suspicion was raised), in participants who later were identified with PBD on WBLDCT ordered by clinicians suspicion, reported clinically relevant worse overall health, physical function, role functioning, social functioning, emotional functioning, and more pain, fatigue, insomnia and general disease symptoms compared to patients that were found to have PBD on pre-planned imaging. No differences were observed for the domains cognitive function, future perspective and body image. The QoL results can be found in Supplementary material.

The findings of PBD with pre-planned imaging did lead to a change of treatment in 19 of 21 cases. One case was further evaluated by Magnetic Resonance imaging and found to be less evident progression than indicated by WBLDCT and another case being a spontaneous fracture which was deemed not to require additional treatment. For PBD found on clinician suspicion 11/16 cases lead to new treatment whereas the remaining 5 already had started new treatment before imaging based on other indication. Most (28/37) found with PBD had achieved less than CR during last treatment while 9 had achieved CR. (Fig. 1b)

Execution of clinically indicated imaging was not delayed due to upcoming preplanned imaging, as the rate of investigations per month per patient was 0.026 1 and 2 months before pre-planned imaging compared to 0.020 3 to 4 months prior to pre-planned imaging. The difference was insignificant and a clear indication that clinicians did not delay well indicated imaging because of imminent pre-planned imaging.

The positive rate of identified PBD by pre-planned WBLDCT was 3.6% in total, 6.1% when performed annually and 2.8% if performed every 6 months. The positive rate of identified PBD by clinically initiated WBLDCT was significantly higher at 9.9% (p = 0.04).

DISCUSSION

Progression of existing lesions or emergence of new lesions are criteria for clinical progression and calls for re-initiation of

Received: 6 December 2022 Revised: 14 June 2023 Accepted: 23 June 2023 Published online: 07 July 2023

Table '	1.	Patient	characteristics	at	diagnosis.
---------	----	---------	-----------------	----	------------

	All		Cases of				
Age mean (range)	65.1 years	(42–83)	65.0 years	(48–82)			
	n	%	n	%			
Gender (Male)	163	61.0	25	67.6	ns		
Myeloma:							
lgG	164	67.7	23	62.2	ns		
IgA	48	14.6	8	21.6	ns		
Light chain	55	17.7	6	16.2	ns		
ISS at diagnosis							
I	119	44.5	12	32.4	ns		
Ш	97	36.3	19	51.4	ns		
Ш	46	17.7	6	16.2	ns		
Missing	5	1.9	0	0.0	ns		
R-ISS at diagr	nosis						
I	69	25.8	5	18.5	ns		
Ш	109	40.8	19	51.4	ns		
Ш	31	11.6	5	18.5	ns		
Missing	58	21.7	8	17.0	ns		
Performance	status (inclu	usion)					
0	157	58.8	14	37.8	<i>P</i> < 0.01		
1	82	30.7	12	32.4	ns		
2	15	5.6	5	13.5	ns		
3	7	2.6	6	16.2	<i>P</i> < 0.01		
4	1	0.4	0	0.0	ns		
Missing	5	1.9	0	0.0	ns		
Cytogenetics							
t(4;14)	13	4.9	1	2.7	ns		
t(14;16)	5	1.9	1	2.7	ns		
del17p	12	4.5	2	5.4	ns		
none of above	121	45.3	20	54.1	ns		
missing	91	34.1	13	35.1	ns		

Patient characteristics. Distribution of gender, age, myeloma type, ISS, R-ISS and cytogenetics, diagnosis and performance status at diagnosis of patients included in study in all patients and in patients where progressive bone disease was found.

treatment or a shift of current treatment [7]. In our study, 21 cases of PBD were found by pre-planned imaging, with 16 of these leading to change of treatment.

In a study by Gavriatopoulou et al. 100 patients with SMM (smoldering myeloma) were prospectively followed for up to 5 years with pre-planned WBLDCT conducted yearly. Of 31 patients with myeloma progression, 10 patients were only identified due to bone lesions found on protocol-scheduled WBLDCT [8]. Although SMM is different from MM, in both settings a substantial number of patients with PBD are only identified with preplanned imaging. A former study using conventional radiography did not find clinical value of serial investigations [3]. This difference is possibly caused by higher

sensitivity of WBLDCT [4, 5, 9]. However, it should be noted that a smaller study similarly found PBD in some patients without additional findings [2].

Early detection of PBD are intuitively important offering initiation of effective treatment in a timely manner. This is supported by our QoL data. Patients where detection was delayed until clinically suspected progression reported more pain, fatigue and disease symptoms. Early identified PBD is not only relevant for initiating anti-myeloma treatment, as the AZABACHE study demonstrated that early re-initiation of ZOL can reduce incidence of further PBD [10].

A drawback to consider is that pre-planned serial imaging would come with additional costs: economic, logistic and increased radiation burden. WBLDCT protocols are fast and comfortable for patients, and significantly reduce radiation exposure (<5 mSv) compared to standard dose CT [11, 12]. The additional radiation burden could be eliminated using magnetic resonance imaging, however this will increase logistics, the cost of time and patient comfort. Overall, according to our data the number of investigations performed to identify cases with PBD would increase.

In our study PBD was found in 3.6% of pre-planned imaging vs in 9.9% of clinician initiated imaging. A 2015 study by Zamagni et al. with serial PET-CT found decreased risk of exclusive bone progression in patients achieving complete metabolic response [13]. Most of our patients with PBD (28/37) had achieved less than CR during last treatment. Our study cannot show if achieving CR would reduce risk of PBD. ISS/R-ISS or cytogenetics was not prognostic, whereas WHO PS at diagnosis was different in the group who experienced PBD in the study (Table 1).

As shown by Raje et al. [14] new bone related events are more common in the first 3 months of treatment with ZOL or denosumab, before full effect of treatment have been achieved. This does not necessarily represent treatment failure. We identified five cases of PBD at pre-planned WBLDCT at 12 months, hereof three cases of spontaneous fracture. These cases may have been such very early events that will normally not be interpreted as progression if the treatment causes a biochemical response. As most patients with PBD found by preplanned imaging (20/21) had achieved CR/VGPR, we considered if some lesions could have occurred during last MM treatment. However, except for the five cases mentioned, all had at least one imaging performed without new findings since end of last treatment. Still care should be taken not to over-interpret and thereby over-treat patients. In doubtful cases supplementary imaging such as MRI or PET/CT will be helpful.

Another approach for monitoring bone disease in MM could be the use of serum or urine markers of bone resorption and bone formation. A study from 2016 investigated if the interval between zoledronic acid infusion could be directed by measuring urine NTX and found that this approach was associated with a low number of skeletal events [15]. However, more data is needed before this approach can be recommended for daily practice.

In conclusion, adding regular pre-planned bone imaging to the current guidelines more than doubled the number of patients with identified PBD. Patients with detected PBD after clinical suspicion reported more pain and reduced QoL. Thus, using regular bone imaging, patients with PBD could be identified at an earlier time point enabling adjusted treatment and efforts before severe bone damage occur. We encourage more studies to be done in this area. If our findings are confirmed it will potentially change the recommendation on how to monitor myeloma bone disease in future guidelines.

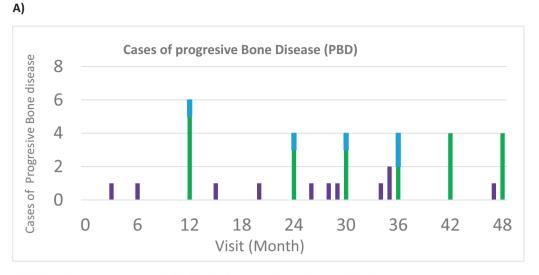

PBD Found by preplanned imaging , but had biochemical progression or other sign of PD at imaging answer

PBD found by preplanned imaging

PBD found by Clinician initiated imaging

Preplanned imaging	Clinician initiated imaging	P value
21/21 (100%)	16/16 (100%)	ns
16/21 (76.1%)	9/16 (56.2%)	ns
6/21 (28.6%)	3/16 (18.8%)	ns
14/21 (66.7%)	10/16 (62.5%)	ns
1/21 (4.7%)	3/16 (18.8%)	ns
16/21 (76.2%)	8/16 (43.6%)	ns
5/21 (23.8%)	3/16 (18.8%)	ns
0/21 (0%)	5/16 (31.3%)	na
19/21 (90.5%)	11/16 (68.75%)	***
2/21 (9.5%)**	5/16 (31.3%)	***
5/21(23.8%)	5/16 (31.3%)	ns
12/21 (57.1%)	9/16 (56.2%)	ns
7/21 (33.3%)	7/16 (43.8%)	ns
4/21 (19.0%)****	2/16(12.5%)****	ns
7/21 (33.3%)	4/16 (25.0%)	ns
8/21 (38.1%)	7/16 (43.8%)	ns
2/21(9.5%)	3/16 (18.8%)	ns
9/21(42.9%)	9/16 (56.3%)	ns
	21/21 (100%) 16/21 (76.1%) 6/21 (28.6%) 14/21 (66.7%) 1/21 (4.7%) 16/21 (76.2%) 5/21 (23.8%) 0/21 (0%) 19/21 (90.5%) 2/21 (9.5%)** 5/21(23.8%) 12/21 (57.1%) 7/21 (33.3%) 4/21 (19.0%)****	Preplanned imaging imaging 21/21 (100%) 16/16 (100%) 16/21 (76.1%) 9/16 (56.2%) 6/21 (28.6%) 3/16 (18.8%) 14/21 (66.7%) 10/16 (62.5%) 1/21 (4.7%) 3/16 (18.8%) 16/21 (76.2%) 8/16 (43.6%) 5/21 (23.8%) 3/16 (18.8%) 0/21 (0%) 5/16 (31.3%) 19/21 (90.5%) 11/16 (68.75%) 2/21 (9.5%)** 5/16 (31.3%) 5/21(23.8%) 5/16 (31.3%) 12/21 (57.1%) 9/16 (56.2%) 7/21 (33.3%) 7/16 (43.8%) 4/21 (19.0%)**** 2/16(12.5%)**** 7/21 (33.3%) 4/16 (25.0%) 8/21 (38.1%) 7/16 (43.8%) 2/21(9.5%) 3/16 (18.8%)

4

Fig. 1 Findings of progressive bone disease over time in newly diagnosed multiple myeloma. a Overview of findings of progressive bone disease (PBD) "PBD clinician-initiated imaging" shows cases found due to imaging performed on clinical suspicion of progressive bone disease and cases with biochemical progression or CRAB, "PBD: preplanned imaging" are cases of progressive bone disease found due to preplanned imaging. 70.3 % of all PBD cases in our study were found by preplanned imaging investigation with whole body low dose-CT. Preplanned imaging investigations were performed at months 12 (n = 89), 24 (n = 79), 30 (n = 181), 36 (n = 164) 42 (n = 126) and 48 (n = 93). **b** Description of findings since last imaging, earlier treatments, type and placement of lesions and results of last treatments for the cases of progressive bone disease in size of existing osteolytic lesion of at least 25% and at least 10 mm. * Reimbursement for maintenance with lenalidomide was not approved until autumn 2019. **One patient was reevaluated with MR in which lesions were less than on WBLDCT. *** The 5 cases in PBD found by preplanned in the found by clinician group was due to already being. in active treatment, which was deemed effective. **** Three cases in PBD found by preplanned imaging indegregation with the PBD found by clinician initiated imaging (month 26).

Michael T. Gundesen ()^{1,2 ⊠}, Jon Thor Asmussen³, Fredrik Schjesvold ()^{4,5}, Annette Juul Vangsted ()⁶, Carsten Helleberg⁶, Einar Haukås⁷, Trine Silkjær⁸, Elena Manuela Teodorescu⁹, Bo Amdi Jensen¹⁰, Tobias S. Slørdahl ()¹¹, Hareth Nahi¹², Anders Waage ()¹¹,

Niels Abildgaard^{1,2}, Thomas Lund^{1,2} and Nordic Myeloma Study Group

¹Department of Hematology, Odense University Hospital, Odense, Denmark. ²Department of Clinical Research, University of Southern Denmark, Odense, Denmark. ³Department of Radiology, Odense University Hospital, Odense, Denmark. ⁴Oslo Myeloma Center, Department of Hematology, Oslo University Hospital, Oslo, Norway. ⁵K.G. Jebsen Centre for B-Cell Malignancies, University of Oslo, Oslo, Norway, ⁶Department of Hematology, Rigshospitalet, Copenhagen, Denmark. ⁷Department of Blood and cancer diseases, Stavanger University Hospital, Stavanger, Norway. ⁸Department of Hematology, Aarhus University Hospital, Aarhus, Denmark. ⁹Department of Hematology Aalborg University Hospital, Aalborg, Denmark. ¹⁰Department of Hematology, Zealand University Hospital, Roskilde, Denmark. ¹¹Department of Hematology, St. Olavs Hospital -Trondheim University Hospital, and Norwegian University of Science and Technology (NTNU), Trondheim, Norway. ¹²Karolinska Institutet, Solna, Sweden. email: michael.tveden.gundesen3@rsyd.dk

DATA AVAILABILITY

The datasets generated during and/or analyzed during the current study are not publicly available due to privacy or ethical restrictions but are available from the corresponding author on reasonable request.

REFERENCES

- Hillengass J, Usmani S, Rajkumar V, Durie BGM, Mateos M, Lonial S, et al. International myeloma working group consensus recommendations on imaging in monoclonal plasma cell disorders. Lancet Oncol. 2019;20:e302–12.
- Abildgaard N, Brixen K, Eriksen EF, Kristensen JE, Nielsen JL, Heickendorff L. Sequential analysis of biochemical markers of bone resorption and bone densitometry in multiple myeloma. Haematologica. 2004;89:567–77.
- Wahlin A, Holm J, Osterman G, Norberg B. Evaluation of serial bone X-ray examination in multiple myeloma. Acta Med Scandinavica. 1982;212:385–7.
- Hillengass J, Moulopoulos LA, Delorme S, Koutoulidis V, Mosebach J, Hielscher T, et al. Whole-body computed tomography versus conventional skeletal survey in patients with multiple myeloma: a study of the International Myeloma Working Group. Blood Cancer J. 2017;7:e599.
- Gundesen MT, Asmussen JT, Haukås E, Schubert M, Abildgaard N, Schjesvold F, et al. prospective study of Skeletal survey versus Low-dose whole-body CT for Osteolytic lesions in Multiple Myeloma. Eur J Haematol. 2022;108:423–9. https:// doi.org/10.1111/ejh.13749.
- Terpos E, Zamagni E, Lentzsch S, Drake MT, García-Sanz R, Abildgaard N, et al. Treatment of multiple myeloma-related bone disease: recommendations from the Bone Working Group of the International Myeloma Working Group. Lancet Oncol. 2021;22:e119–30.
- Kumar S, Paiva B, Anderson KC, Durie B, Landgren O, Moreau P, et al. International Myeloma Working Group consensus criteria for response and minimal residual disease in multiple myeloma. Lancet Oncol. 2016;17:328–46.
- 8. Gavriatopoulou M, Boultadaki A, Koutoulidis V, Ntanasis-Stathopoulos I, Bourgioti C, Malandrakis P, et al. The Role of Low Dose Whole Body CT in the Detection of

Progression of Patients with Smoldering Multiple Myeloma. Blood Cancer J. 2020;10:93.

- Princewill K, Kyere S, Awan O, Mulligan M. Multiple Myeloma Lesion Detection With Whole Body CT Versus Radiographic Skeletal Survey. Cancer Investig. 2013;31:206–11.
- García-Sanz R, Oriol A, Moreno MJ, Rubia JDL, Payer AR, Hernández MT et. al. Zoledronic acid as compared with observation in multiple myeloma patients at biochemical relapse: results of the randomized AZABACHE Spanish trial. 2015;100:1207–13. https://doi.org/10.3324/haematol.2015.128439.
- Horger M, Claussen DC, Bross-Bach U, Vonthein R, Trabold T, Heuschmid M, et al. Whole-body low-dose multidetector row-CT in the diagnosis of multiple myeloma: an alternative to conventional radiography. Eur J Radio. 2005;54:289–97.
- Hemke R, Yang K, Husseini J, Bredella MA, Simeone FJ. Organ dose and total effective dose of whole-body CT in multiple myeloma patients. Skelet Radiol. 2020;49:549–54.
- Zamagni E, Nanni C, Mancuso K, Tacchetti P, Pezzi A, Pantani L, et al. PET/CT Improves the Definition of Complete Response and Allows to Detect Otherwise Unidentifiable Skeletal Progression in Multiple Myeloma. Clin Cancer Res. 2015;21:4384–90.
- Raje N, Terpos E, Willenbacher W, Shimizu K, García-Sanz R, Durie B, et al. Denosumab versus zoledronic acid in bone disease treatment of newly diagnosed multiple myeloma: an international, double-blind, double-dummy, randomised, controlled, phase 3 study. Lancet Oncol. 2018;19:370–81.
- Raje N, Vescio R, Montgomery CW, Badros A, Munshi N, Orlowski R, et al. Bone Marker–Directed Dosing of Zoledronic Acid for the Prevention of Skeletal Complications in Patients with Multiple Myeloma: Results of the Z-MARK Study. Clin Cancer Res. 2016;22:1378–84.

ACKNOWLEDGEMENTS

The authors would like to thank Danish Cancer Society, Nordic Cancer Union and Nordic Myeloma Study Group for supporting the study. First author also thanks the OUH PhD Fund and Region of Southern Denmark PhD Fund.

AUTHOR CONTRIBUTIONS

All authors have reviewed, revised and approved final manuscript. MTG and TL has prepared the manuscript and graphs/figures. AW, NA, TL, JTA and HN I was active in the planning of the study and implementation of the study. JTA planned imaging and evaluated investigations. FS AJV, CH, EH, TS, EMT, BAJ, TSS, NA and TL was active in inclusion, evaluation and follow up of patients.

COMPETING INTERESTS

The authors declare no competing interests.

ADDITIONAL INFORMATION

Supplementary information The online version contains supplementary material available at https://doi.org/10.1038/s41408-023-00880-0.

Correspondence and requests for materials should be addressed to Michael T. Gundesen.

Reprints and permission information is available at http://www.nature.com/ reprints

Publisher's note Springer Nature remains neutral with regard to jurisdictional claims in published maps and institutional affiliations.

Open Access This article is licensed under a Creative Commons Attribution 4.0 International License, which permits use, sharing, adaptation, distribution and reproduction in any medium or format, as long as you give appropriate credit to the original author(s) and the source, provide a link to the Creative Commons license, and indicate if changes were made. The images or other third party material in this article are included in the article's Creative Commons license, unless indicated otherwise in a credit line to the material. If material is not included in the article's Creative Commons license and your intended use is not permitted by statutory regulation or exceeds the permitted use, you will need to obtain permission directly from the copyright holder. To view a copy of this license, visit http:// creativecommons.org/licenses/by/4.0/.

© The Author(s) 2023